



MP Debray

Femme, 61 ans

Anomalie radiographique de découverte
fortuite

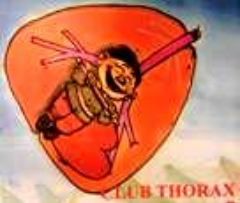

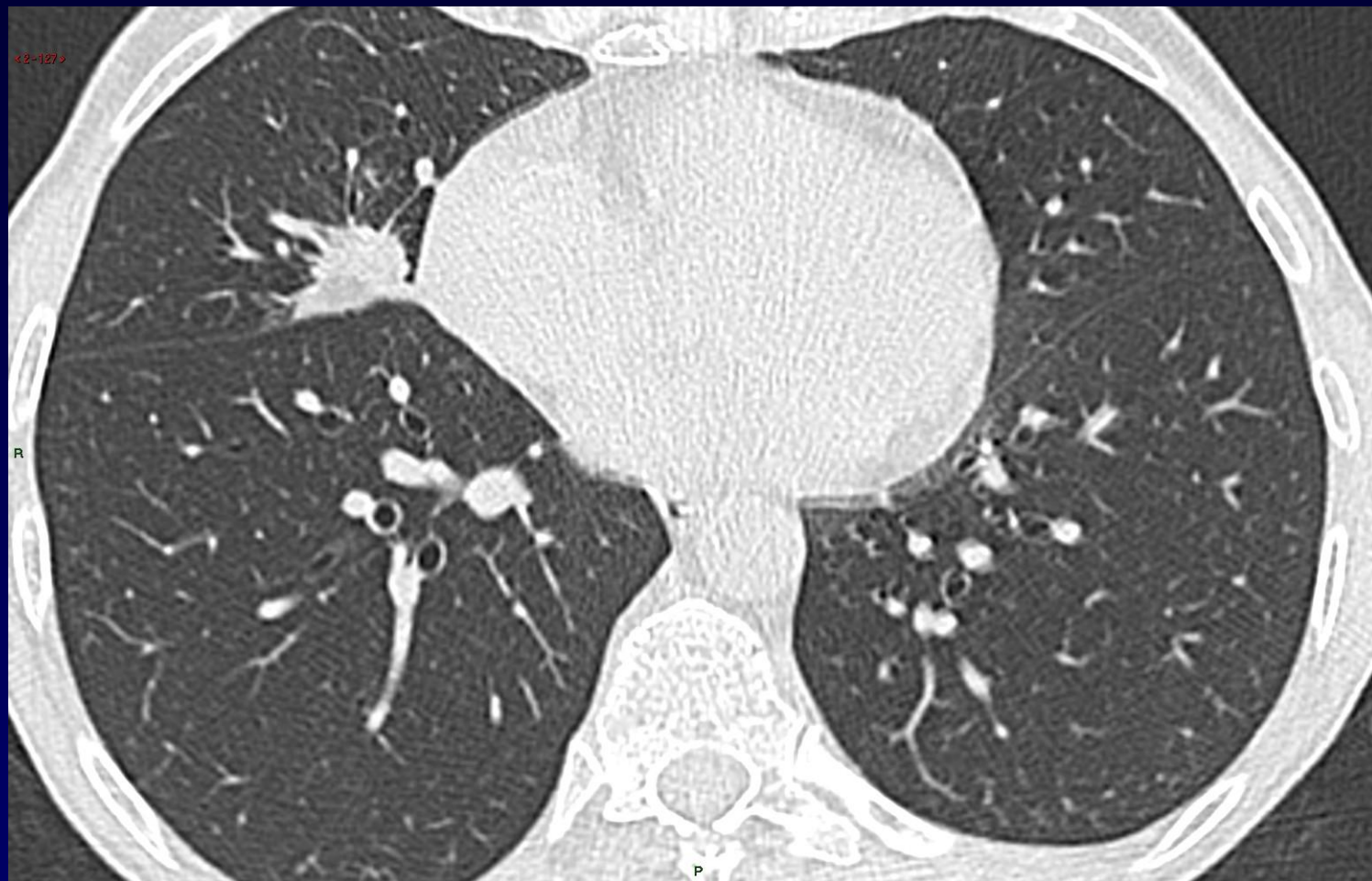

Biopsies per fibroscopie
saignement incontrôlé



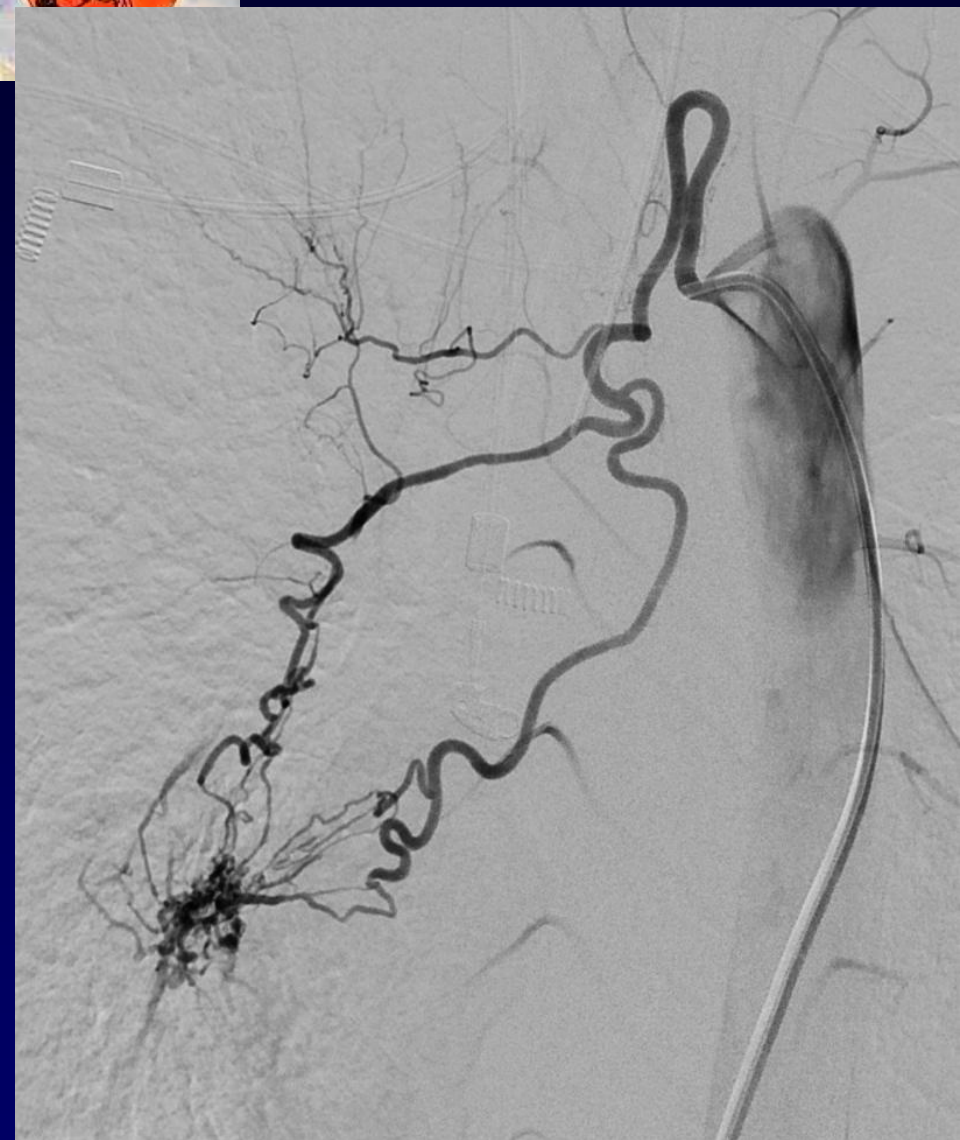

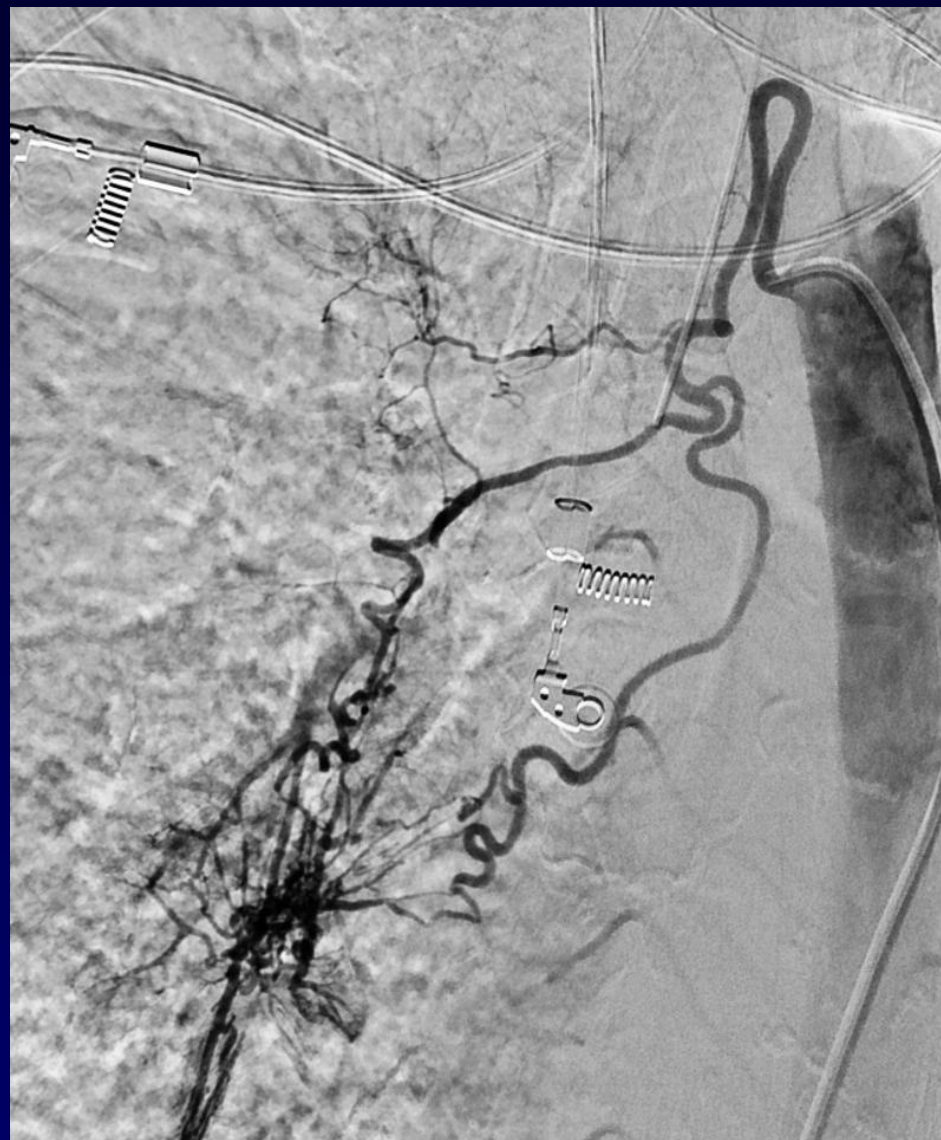

artério-embolisation bronchique







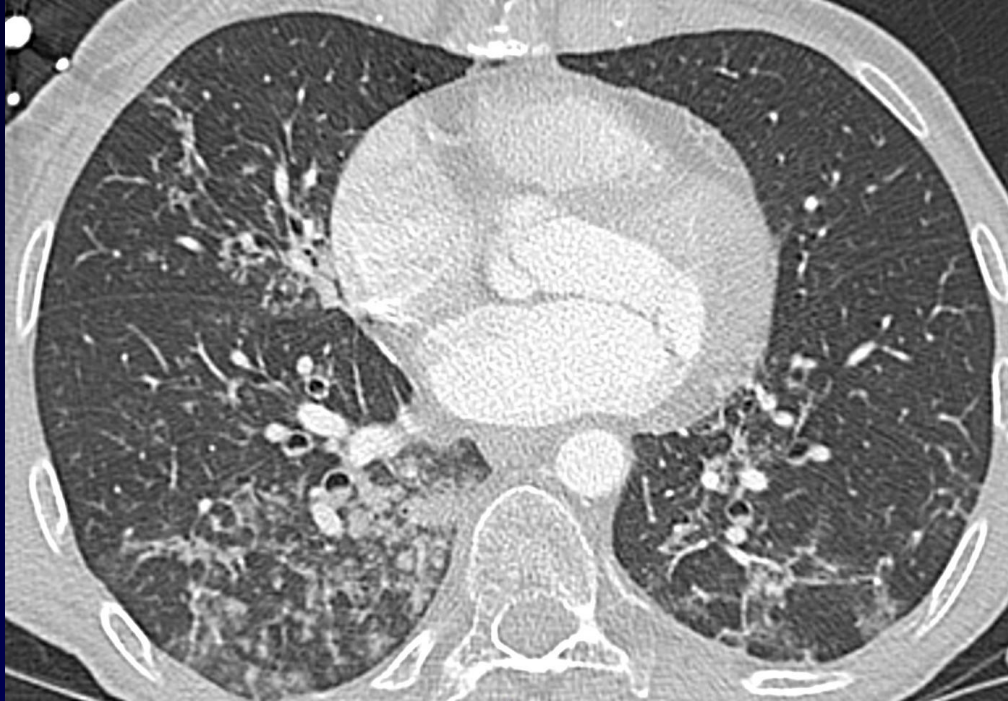

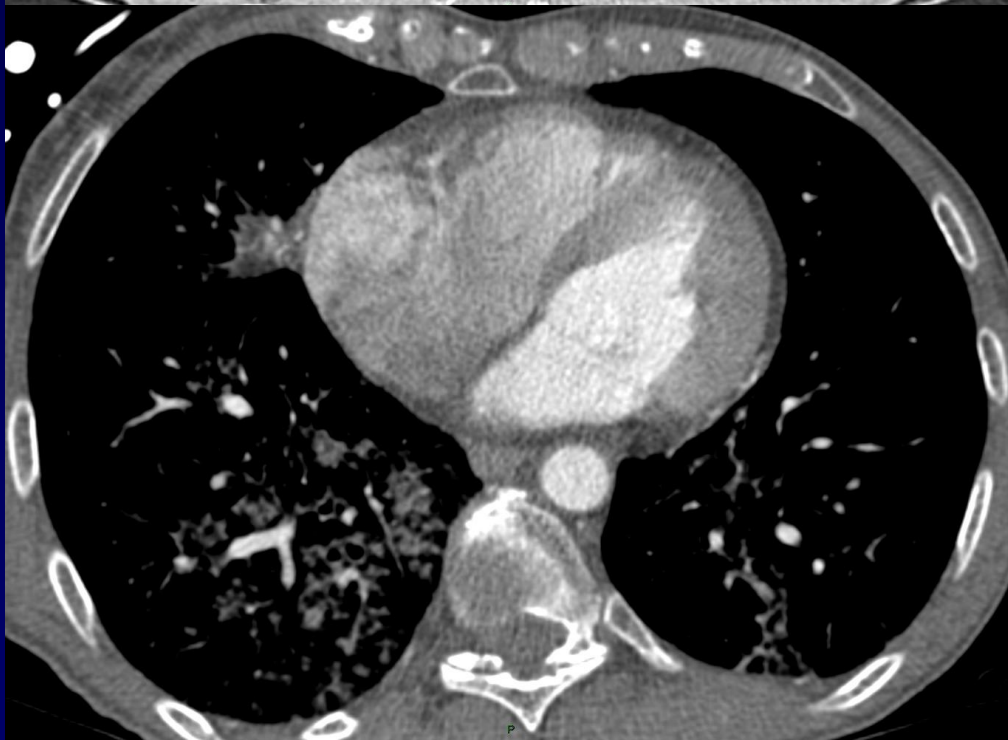

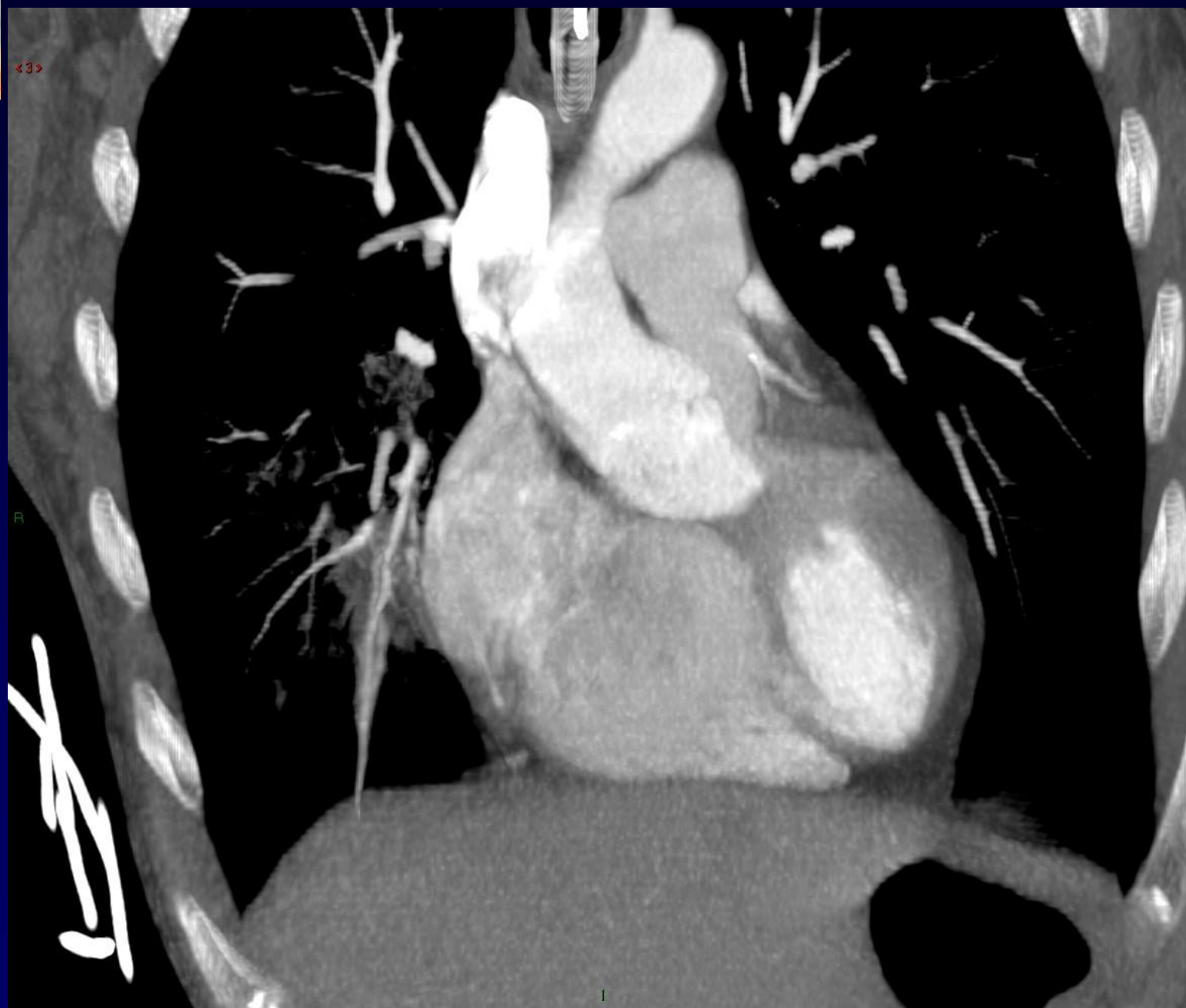

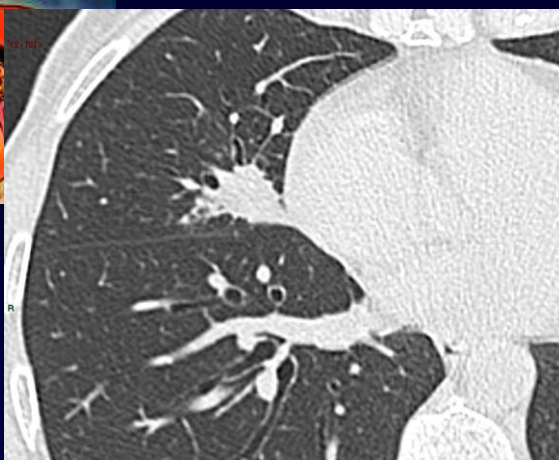

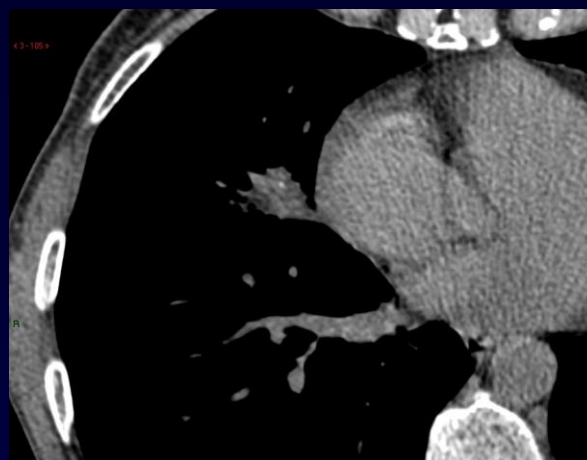

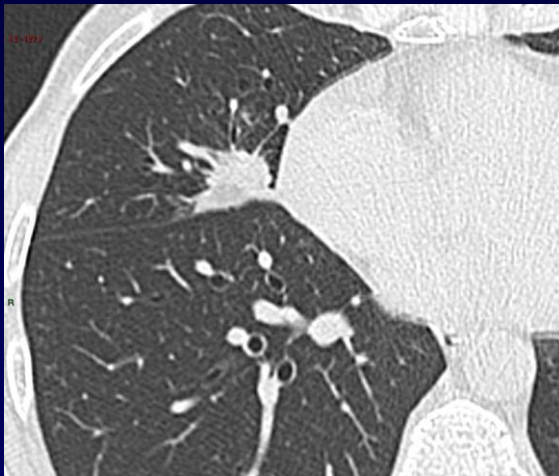

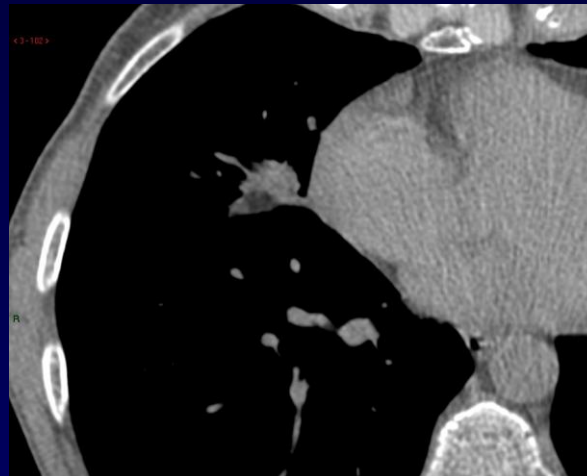

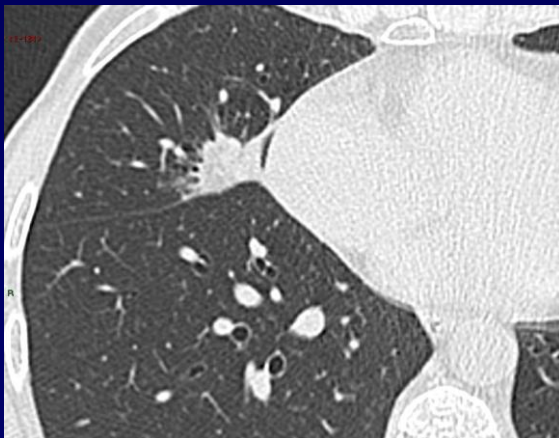

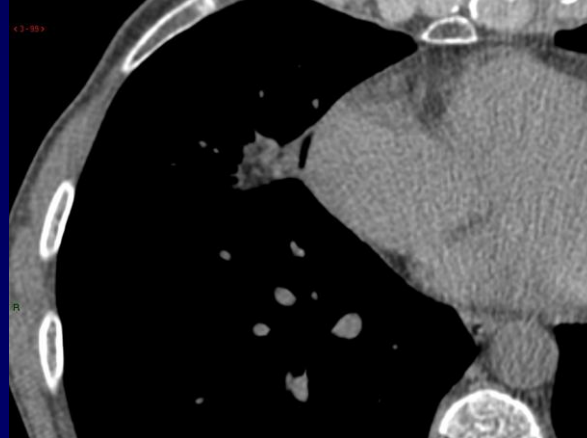

TDM thoracique
2 semaines plus tôt



Diagnostic ?

Lobectomie moyenne

Pneumonie lipidique

Interrogatoire

Anorexie dans l'adolescence, absorption d'huile de paraffine

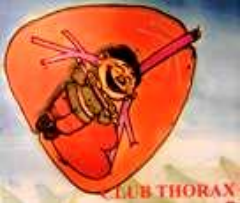

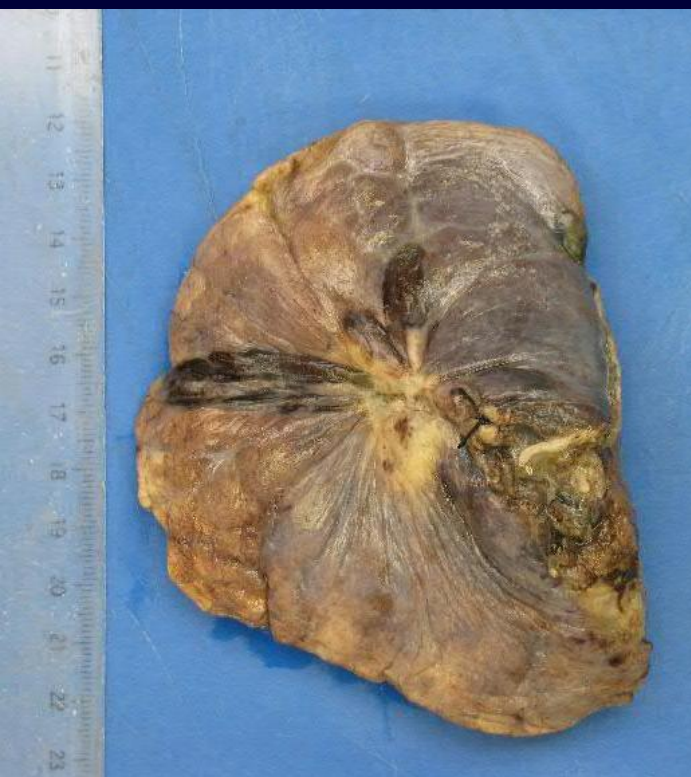

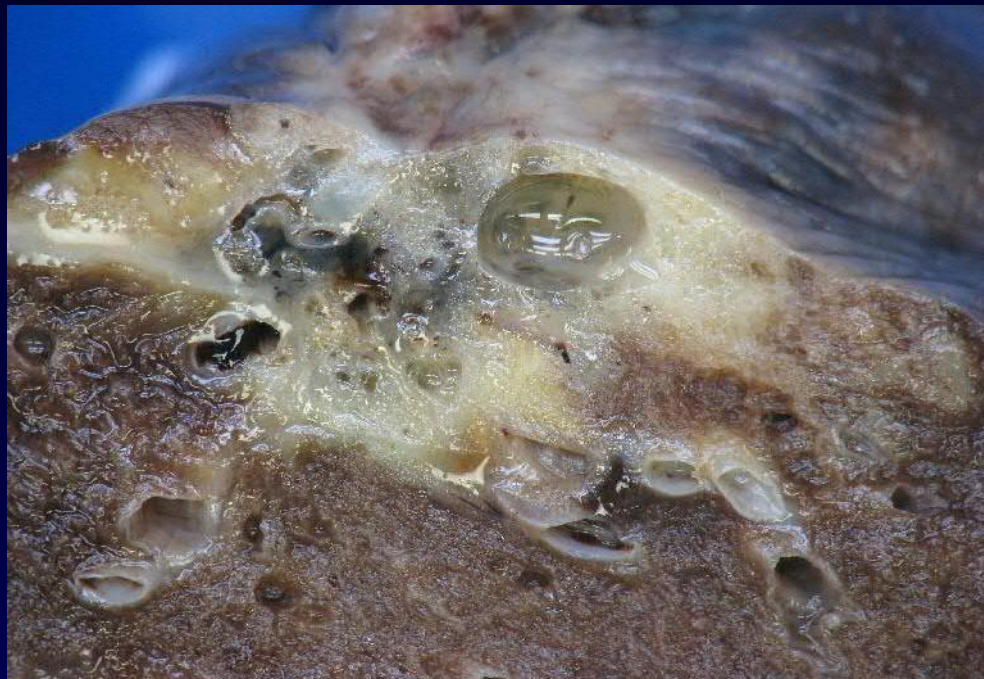

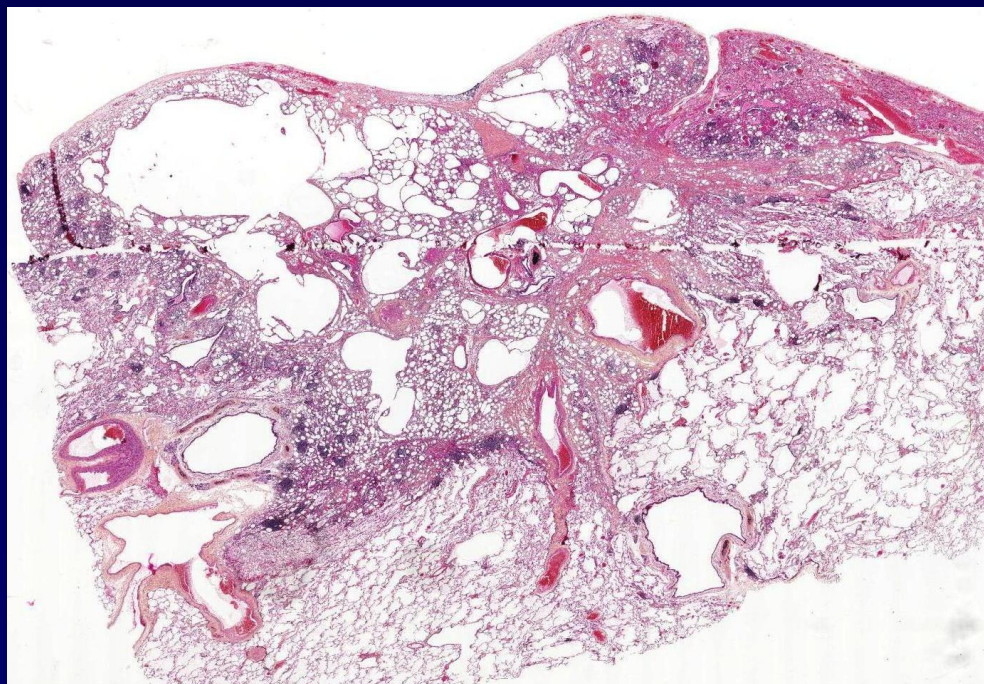

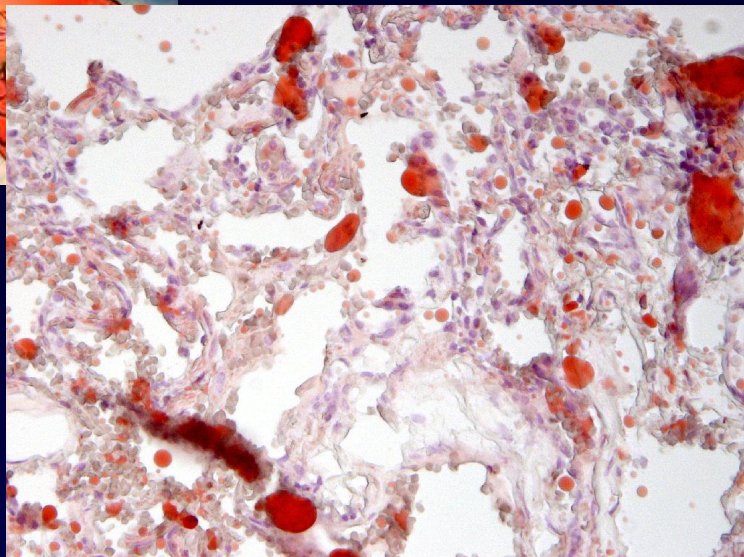

Coloration huile rouge



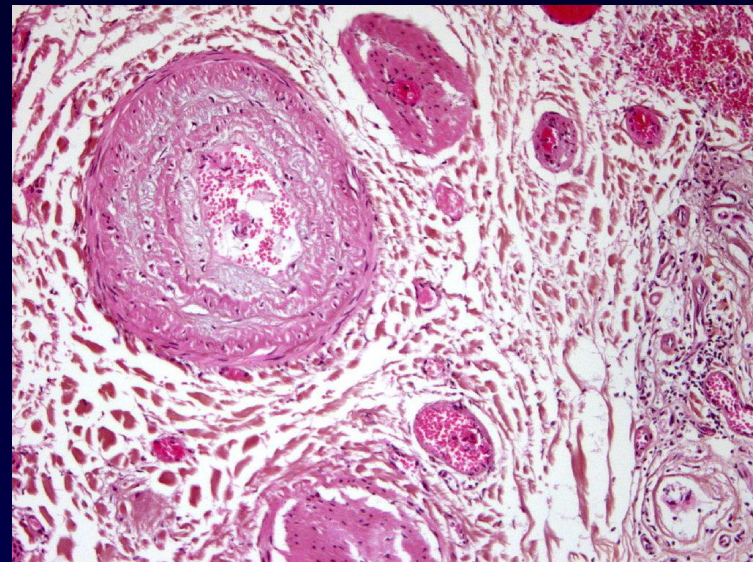

Vaisseaux remaniés



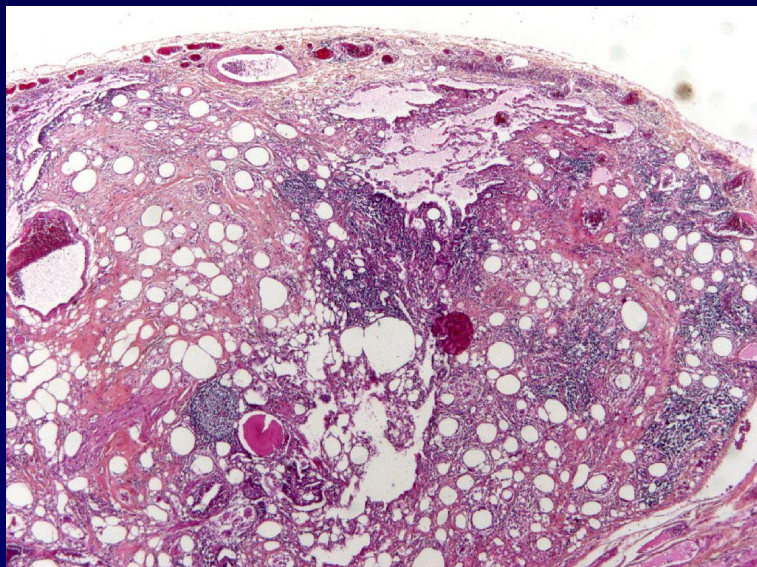

Coloration HPS



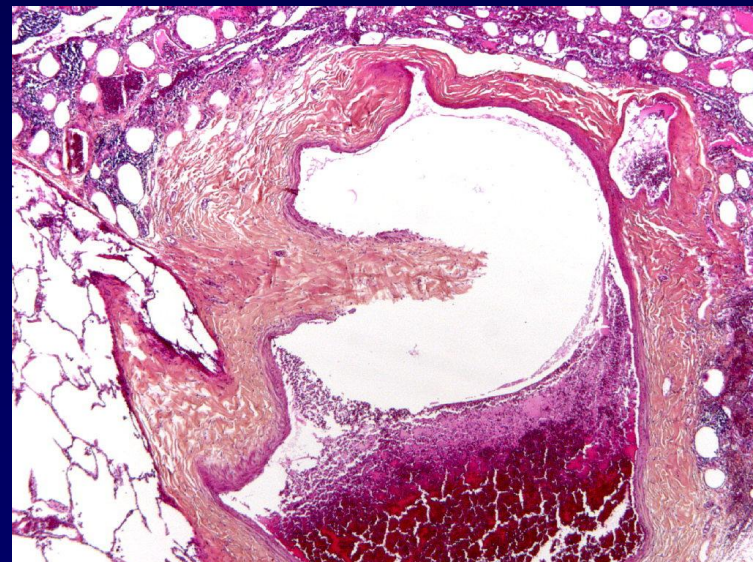

Remerciements au Dr Aurélie Fabre